Asian Journal of Orthopaedic Research

6(3): 25-30, 2021; Article no.AJORR.76365

Tuberculous Dactylitis-A Case Report

Rahul Bharadwaj a#, Vipin Sharma at, Seema Sharma at, Pankit Shekhar b*# and Harshita Udaiwal ax

^a Department of Orthopedics, Dr RPGMC, Kangra at Tanda, India. ^b Institution Civil Hospital, Palampur, Dr Rajendra Prasad Govt Medical College, Kangra at Tanda, India.

Authors' contributions

This work was carried out in collaboration among all authors. All authors read and approved the final

Article Information

(1) Dr. Vithal B. Shendge, University of Toledo Medical Centre, USA. (2) Dr. Ikem, Innocent Chiedu, Obafemi Awolowo University, Nigeria.

(3) Dr. Parth Trivedi, Civil Hospital Campus, India.

Reviewers:

(1) Ubiratan Brum de Castro, Federal University of Minas Gerais, Brazil.

(2) Soldati Enrico, Aix Marseille University, France.

Complete Peer review History, details of the editor(s), Reviewers and additional Reviewers are available here: https://www.sdiarticle5.com/review-history/76365

Case Report

Received 07 September 2021 Accepted 15 November 2021 Published 01 December 2021

ABSTRACT

Tuberculous dactylitis is an unusual form of osteoarticular tuberculosis involving the short tubular bones of hands and feet. We report the case of a three-year-old female child who was diagnosed with tuberculous dactylitis, involving metacarpal of hand. Her diagnosis was delayed due to lack of suspicion of this rare entity. The report also examines the diagnostic difficulties faced by clinicians in arriving at an accurate diagnosis.

Keywords: Dactylitis; spina ventosa; tuberculous osteomyelitis.

1. INTRODUCTION

Osteoarticular tuberculosis (TB) is a relatively rare presentation of TB, constituting around

10%-15% of all cases of extrapulmonary TB [1]. Tuberculous infection of metacarpals, metatarsals, and phalanges of hands and feet is known as tuberculous dactylitis. Eighty-five

[#] MS(Orth).

[†] MNÀMS.

^{*} MS(Student).

^{*}Corresponding author: Email: pankitshekhar28march1993@gmail.com;

percent of the patients are younger than six years of age [2]. Tuberculosis at this site is quite unusual leading to confusion in diagnosis and delays in proper treatment. Since tuberculous dactylitis mimics conditions like chronic pyogenic osteomyelitis and malignancy , hence proper assessment of patient with establishment of definitive diagnosis is absolutely essential before embarking upon a definitive treatment option.

2. CASE REPORT

A 3-year-old female child of migrant labourer presented to us with swelling on dorsum of right hand for last 6 month. Initially swelling was insidious in onset but showed rapid growth in last 3 weeks (Fig. 1). There was no history suggestive of antecedent trauma. Patient was febrile for last 7 days with functional impairment in the form of inability to grasp objects. Taking into account long history a possibility of tuberculosis was kept at this stage, however other supporting features i.e. loss of weight and appetite, history of antitubercular drug intake, and history of contact with tubercular patient were found absent. Lab investigations revealed Anaemia (Hb=7.2 mg/dl, Haematocrit 24.2%)

while Total and Differential leucocyte count were in normal range.

Digital radiography of right hand revealed scalloping of the third metacarpal with underlying subtle cortical irregularities and osteopenia (Fig. 2). At this stage possibilities of neoplasia and an aetiology infective were entertained. tomography Computerised revealed destructive area involving third metacarpal bone with flaring of medullary cavity with destruction along lateral aspect with significant soft tissue content along fascial planes with extension and fullness in the carpel tunnel (Fig.3). Since clinically there was a fluctuant swelling on dorsum of hand, ultrasonography was done which revealed dorsal hypoechoic collection 1.6x1.8 cm indicative of soft tissue collection over right hand and underlying cortical irregularity of right metacarpals were noted. Aspiration of the swelling revealed purulent material. No microorganisms were detected from the aspirate, while cartridge-based nucleic acid amplification test (CBNATT) detected Mvcobacterium Tuberculosis. Patient initiated on Antitubercular therapy as per INDEX tuberculosis quidelines and showed resolution of symptoms and signs, with functional improvement at one year follow up (Fig.4).

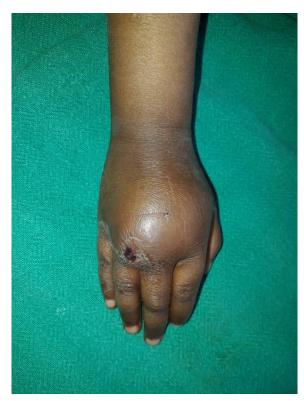

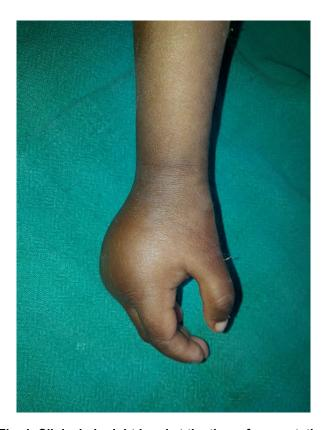

Fig. 1. Clinical pic right hand at the time of presentation

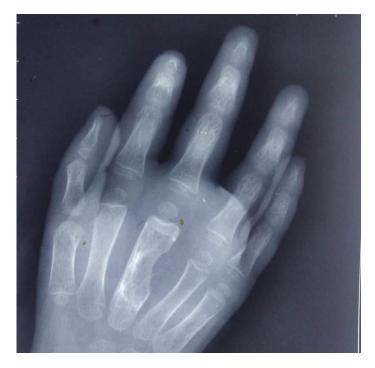

Fig. 2. Radiograph showing scalloping of the 3rd meracarpal , subtle cortical irregularities and Osteopenia

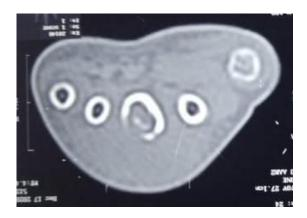

Fig. 3. CT Scan showing lytic destructive area 3rd metacarpal bone, flaring of medullary cavity with destruction

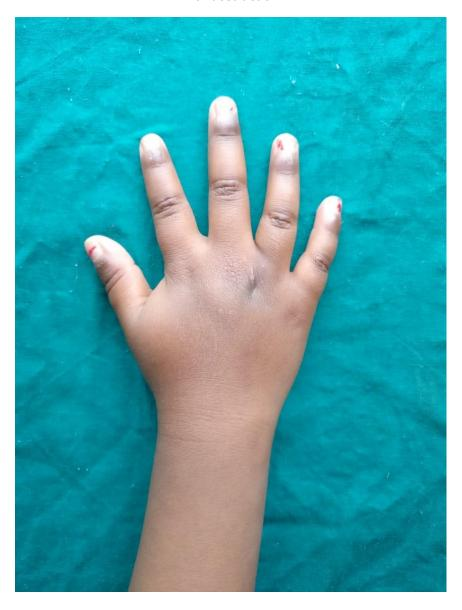

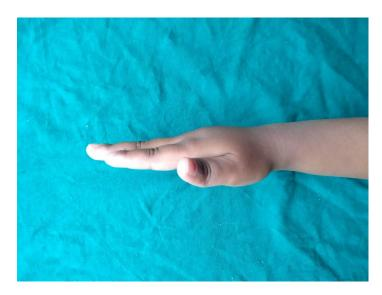

Fig. 4 Clinical pics post ATT at one year

3. DISCUSSION

Diagnosis of skeletal tuberculosis in children is based more on suspicion as classical features on history, clinical examination and investigations may be absent. This could be due to various factors like absent high index of suspicion and poor awareness among the clinicians regarding this condition in children, atypical presentation, uncommon beyond 6 years of age ,absence of pulmonary concomitant involvement and paucibacillary nature of lesion [3,4]. Still differential diagnosis of dactylitis including pyogenic osteomyelitis. sarcoidosis enchondroma need to be excluded considering their features on X Ray and histopathology. While osteomyelitis and enchondroma present as a skeletal lytic lesion, skeletal sarcoidosis has a lacy pattern of lytic lesion with periosteal reaction akin to Tuberculosis [5]. However careful consideration of history, clinicoradiological correlation and histopathology together can help arrive at diagnosis of skeletal tuberculosis. In the present case the diagnosis of tuberculous dactylitis was established on basis of long history, cortical destruction on X Ray, and positive CBNAAT for Tuberculosis from aspirate.

Some studies have suggested to start Antitubercular therapy(ATT) without delay even in a suspicion of tuberculosis on clinic-radiological presentation [6]. In the present case there was no classical presentation of skeletal tuberculosis. Long disease history (6 months) and a poor socioeconomic status were the only supporting observation. Although Anaemia was

noted on initial investigation, DLC was found to be in normal range. Aspiration revealed purulent material but detection of tuberculosis on CBNAAT along with cortical destruction of third metacarpal clinched the diagnosis of tubercular dactylitis. Therefore, tuberculous dactylitis, although representing a rare manifestation of skeletal tuberculosis, should be taken into consideration in case of children with swelling hands .The diagnosis can be established after meticulous exclusion of other pathologies with identical presentation.

4. CONCLUSION

Skeletal Tuberculosis has very low incidence and tuberculous dactylitis is a rare entity. The patients presenting with swelling hand may be misdiagnosed as pyogenic osteomyelitis , malignancy or other granulomatous conditions. As no single feature is resolutive for the tubercular aetiology , a collective approach involving anamnesis , clinicoradiology along with histopathological diagnosis are mandatory to establish diagnosis of tubercular osteomyelitis and initiate appropriate treatment.

CONSENT

As per international standard informed and written participant consent has been collected and preserved by the authors.

ETHICAL APPROVAL

No ethical issues are involved in this manuscript.

COMPETING INTERESTS

Authors have declared that no competing interests exist.

REFERENCES

- Ahammadunny R, Rathish B, Wilson A, Warrier A. Pubic symphysis tuberculosis: A diagnostic dilemma. Int J Mycobacteriol. 2021;10:98-100.
- 2. Salimpour R, Salimpour P. Picture of the month. Arch Pediatr Adolesc Med.1997;151(8): 851–852.
- 3. Sunderamoorthy D, Gupta V, Bleetman A. TB or not TB: an unusual sore finger.

- Emergency Medicine Journal. 2001;18:490–491.
- Panchonia Kulkarni CV, Meher R, Mandwariya S. Isolated tuberculous dactylitis [Spina ventosa] in a 9 year old boy-a rare entity. International Journal of Basic and Applied Medical Sciences. 2012;2:55.
- 5. Jha S, Dhooria A, Jain S. Tuberculous dactylitis: A rare form of skeletal tuberculosis. J Clin Rheumatol. 2020;26(5):e93.
- Index TB Guidelines.
 Available:http://www.tbonline.info/media/up loads/documents/ index-tb_guidelines_-_green_colour_2594164.pdf.
 [Last accessed 2020 Dec 15].

© 2021 Bharadwaj et al.;; This is an Open Access article distributed under the terms of the Creative Commons Attribution License (http://creativecommons.org/licenses/by/4.0), which permits unrestricted use, distribution, and reproduction in any medium, provided the original work is properly cited.

Peer-review history:
The peer review history for this paper can be accessed here:
https://www.sdiarticle5.com/review-history/76365